Original Research Article Complications of chronic suppurative otitis media: A study in Azamgarh district Uttar Pradesh

MK Gupta^{1*}, Ravi Gupta²

¹Associate Professor, Department of ENT, Govt. Medical College, Azamgarh, Uttar Pradesh, India ²Resident, Department of ENT, Govt. Medical College, Azamgarh, Uttar Pradesh, India

Received: 06-02-2021 / Revised: 15-03-2021 / Accepted: 25-04-2021

Abstract

Introduction and objective: Chronic Suppurative Otitis Media is commonly associated with complications. Both types of CSOM that is Tubotymtanic disease and Atticoantral disease are associated with numerous complications. CSOM of AAD type is commonly associated with serious complications. Cholesteatoma has a bone erosion effect, which can lead to intracranial complications. Objective of this study was conducted to find the incidence of various complications in CSOM in distt Azamgarh, Uttar Pradesh. **Material and method:** Cross-sectional study was conducted in department of ENT government medical college Azamgarh, Uttar Pradesh, between January 2018 to January 2020. The data was analysed using Microsoft excel and SPSS version 20 statistical software. Descriptive statistics were used. The study was approved by the Institutional Ethics Committee. **Results**: Study comprises 140 male and 180 female study subjects. 190 cases had bilateral disease. 70 cases had right ear disease and 60 cases had left ear disease. Out of 320 cases 20% presented with complications. Out of which 50 cases had extracranial complications. Brain abscess and meningitis are most common intracranial complications. **Keywords:** Cholestetoma; Extracranial complications; intracranial complications.

This is an Open Access article that uses a fund-ing model which does not charge readers or their institutions for access and distributed under the terms of the Creative Commons Attribution License (http://creativecommons.org/licenses/by/4.0) and the Budapest Open Access Initiative (http://www.budapestopenaccessinitiative.org/read), which permit unrestricted use, distribution, and reproduction in any medium, provided original work is properly credited.

Introduction

Chronic suppurative otitis media (CSOM) is most common cause of morbidity and mortality in poor sosciological class of indian population[1].Poverty and ignorance is mostly implicated in this scenorio. People neglect the otorrhea and are reluctant to consult the ent surgeon in early stages. Unqualified quacks worsen the situations. Cholesteatoma goes undiagnosed even in late stages[2].CSOM is a disease associated with complications if not managed in time. Because of unawareness, lack of literacy and delayed presentation the management turn into more complex. Although the occurrence of higher antibiotics, chronic otitis media create a risk to ENT surgeons due to the various intra cranial and extra cranial complications. Progressive erosion of the bone is caused by these complications therefore increasing the risk of damage to exposed labyrinth, the dura and facial nerve. Prior to antibiotic era, intracranial (IC) complications occurred in 2.3-4% cases. With the advent of newer antibiotics and newer surgical techniques, the complications have been greatly reduced from 2.3-4% to 0.15-0.04%. Similarly, decrease in mortality has been observed from 25 to 8%. Though there is an overall decline in the rate of complications of otitis media, life threatening complications are still seen to exist. The reasons behind this may be the changing virulence and susceptibility of bacteria, the state of individual patient and late presentation[3].CSOM remains a serious concern, particularly in developing countries and socioeconomically poor regions[4]. Complications of CSOM can be classified as extracranial (EC) or intracranial (IC)[5,6].Extracranial complications include mastoid abscess, petrositis, labyrinthitis, facial

*Correspondence

Dr.M K Gupta

Associate Professor , Department of ENT, Govt. Medical College, Azamgarh, Uttar Pradesh, India. **E-mail:** <u>mahendrakumargupta1962@gmail.com</u> nerve paralysis (FNP), and Bezold's abscess.

Intracranial complications involves intracranial abscess, including extradural, subdural, perisigmoid sinus, epidural, and brain abscesses; lateral sinus thrombophlebitis (LST), meningitis, and otitic hydrocephalus. The pathophysiology of complications of CSOM remains somewhat of a mystery. Owing to the rarity of complications, few systematic studies have been performed. The pathways of EC and IC complications include thrombophlebitis of the venules of the adjoining cranial bones, bone erosion by pressure or enzymatic actions, preformed pathways, and hematogenous spread[7]. This study was conducted to find the incidence of various complications in CSOM in Azamgarh district Uttar Pradesh.

Material and method

Study was conducted in department of ENT, government medical college Azamgarh, Uttar Pradesh. Cross-sectional study was done of records of patients admitted between January 2018 to January 2020. The data was analysed using Microsoft excel and SPSS version 20 statistical software. Descriptive statistics were used. Association between various variables was assessed.

Ethical approval

The study was approved by the Institutional Ethics Committee **Results and observations**

Three hundred twenty study subjects were studied during this period. Age group was between 6 years to 60 years. There were 140 male and 180 female study subjects. 190 cases had bilateral disease. 70 cases had rt ear disease and 60 cases had lt ear disease. The otitis media with complications usually occurred between the ages of 8–55 years. Forty eight study subjects belongs to age below 10 years and only 16 study subjects belongs to higher age group 51-60 years. The majority of study subjects were in the age group of 21-30 years (Table 1)

age sex wise distribution of study			
	Number	Percent	
Gender			
Male	140	43	
Female	180	57	
Age (in y	years)		
0-10	48	15	
11-20	80	25	
21-30	112	35	
31-40	32	10	
41-50	32	10	
51-60	16	5	

Table 1: Age sex wise distribution of study subjects

Figure 1 depict that the distribution of study subjects with and without complications. Out of 320 cases of csom ,64 cases (20%) presented with complications ,256 (80%) were without complications. (figure 1)

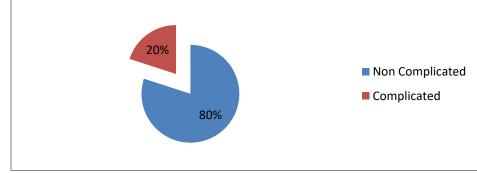

Fig 1:Incidence of complication

Figure 2 show that the incidence of extracranial and intracranial complications in cases. Sixty four were identified with complications, in which, 50 cases had extracranial complication and 14 cases had intracranial complication. (figure 2)

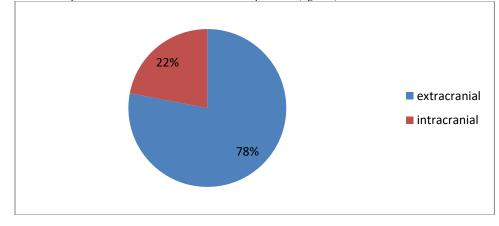

Fig 2:Incidence of extracranial and intracranial complications

Table 2 illustrates that the distribution of cases with respect to types of complications. Out of 50 extracranial cases, masoid abcess ,labyrinthitis, facial paralysis are most common extracranial complications. Majority of extracranial cases belongs to mastoid Abcess (46%). Out of 14 intraracranial cases, meningitis and brain abscess are most common intracranial complications.(table 2) Table 2: Distribution of cases with respect to Types of complications.

istribution of cases with respect to Types of con			
Types of complications	s Number	Percent	
Extracranial (n= 50 ca	ses)		
Mastoid Abscess	23	46	
Labyrinthitis	12	24	
Facial Paralysis	15	30	
Intracranial (n= 14 cas	ses)		
Meningitis	6	56	
Brain Abscess	8	44	
	CSOM is	aamman	

Discussion

CSOM is commonly associated with complications leading to

Gupta and Gupta International Journal of Health and Clinical Research, 2021; 4(8):226-228 www.ijhcr.com

morbidity and mortality. Poverty and ignorance is the main cause of diagnostic delay[2]. In our study the age of the youngest patients was 6 years and oldest 60 years. Congenital cholesteatoma was seen in younger age groups. Acquired choleastetoma was seen in 20 to 30 yrs of age gp. This was similar to a report by Sharma et al[3].In our study male female ratio was 43% to 57%. A study by Dubey et al [7]showed similar gender distribution. In this study extracranial complications were more commonly seen. Most common extracranial complication was Mastoid Abscess. Next common complication was facial paralysis. A study by Mittal et al[1]showed similar finding. In this study intracranial complications were seen in 14 cases. Meningitis and brain abscess were most common intracranial complications. According to studies done by murthy et al [8], cerebellar abscess was most common. Previous studies of large series of patients have shown CSOM complication rates similar to the rates in our series. Kangsanarak et al[9] reviewed 17,000 patients with suppurative otitis media and found 102 cases with IC and EC complications; they calculated the prevalence of complications as 0.69% among the population with suppurative otitis media. In another series of 24,321 otitis media patients from a 13-year period, Kangsanarak et al[10] reported 87 cases with 140 IC complications, representing a prevalence of 0.36% for IC complications. Mustafa et al. [11]found that among 1,803 patients with chronic otitis media with cholesteatoma during a 10-year period (1994-2004) in Kosovo, 91 patients (5%) had complications.

Only a few studies have reported the incidence of facial nerve paralysis[12-14].Similar finding shown in present study. Brain abscess is the most common IC complication that can be caused by extensive cholesteatoma. Temporal lobe abscess is most commonly found IC abscess. Prompt management with the support of a neurosurgeon gave a good result with zero mortality[7,10,15] **Conclusion**

Ignorance, poverty and delay in proper diagnosis is the main cause of occurrences of complications of CSOM in India. Awareness about the disease, early diagnosis, proper investigations and judicious use of antibiotics can decrease the incidence of complications of csom. **References**

- Mittal R, Lisi CV, Gerring R. Current concepts in pathogenesis and treatment of chronic suppurative otitis media. J Med Microbiol 2015;64:1103-116.
- 2. Poursadegh M. Hashemi G, Jalali M. Evaluation of anatomical variations of vestibular aqueduct dimensions in temporal bone

Conflict of Interest: Nil Source of support:Nil CT scan. Med J Islam Repub Iran.2000;14:199-202.

- Sharma N, Jaiswal AA, Bannerjee PK, Garg AK. Complications of chronic suppurative otitis media and their management: A single institution 12 years experience. Indian J otolaryngol head neck surg 2015;67(4):353-360.
- Mostafa BE, El Fiky LM, El Sharnouby MM.Complications of suppurative otitis media: still a problem in the 21st century. ORL J Otorhinolaryngol Relat Spec.2009; 71(2):87–92
- Osma U, Cureoglu S, Hosoglu S. The complications of chronic otitis media: report of 93 cases. J Laryngol Otol.2000; 114:97– 100
- Seven H, Coskun BU, Calis AB, Sayin I, Turgut S (2005) Intracranial abscesses associated with chronic suppurative otitis media. Eur Arch Otorhinolaryngol.2005; 262(10):847–851
- Dubey SP, Larawin V, Molumi CP.Intracranial spread of chronic middle ear suppuration. Am J Otolaryngol.2010; 31(2):73–77
- Murthy PS, Sukumar R, Hazarika P, Rao AD, Mukulchand, Raja A. Otogenic brain abscess in childhood. Int J Pediatr Otorhinolaryngol. 1991;22:9-17.
- Kangsanarak J, Fooanant S, Ruckphaopunt K, Navacharoen N, Teotrakul S .Extracranial and intracranial complications of suppurative otitis media: report of 102 cases. J Laryngol Otol .1993;107:999–1004
- Kangsanarak J, Navacharoen N, Fooanant S, Ruckphaopunt K. Intracranial complications of suppurative otitis media: 13 years' experience. Am J Otol.1995; 16(1):104–109
- Mustafa A, Heta A, Kastrati B, Dreshaj Sh.Complications of chronic otitis media with cholesteatoma during a 10-year period in Kosovo. Eur Arch Otorhinolaryngol.2008; 265(12):1477– 1482
- Altuntas A, Unal A, Aslan A, Ozcan M, Kurkcuoglu S, Nalca Y. Facial nerve paralysis in chronic suppurative otitis media: ankara numune hospital experience. Auris Nasus Larynx.1998; 25(2):169–172
- 13. Yetiser S, Tosun F, Kazkayasi M.Facial nerve paralysis due to chronic otitis media. Otol Neurotol.2002; 23(4):580–588
- 14. Savic DL, Djeric DR. Facial paralysis in chronic suppurative otitis media. Clin Otolaryngol.1989; 14:515–517
- Samuel J, Fernandes CM, Steinberg JL. Intracranial otogenic complications: a persisting problem. Laryngoscope. 1986; 96(3):272–8.